# I - Le Ligament Tibio Fibulaire Antéro Distal (LTFAD)



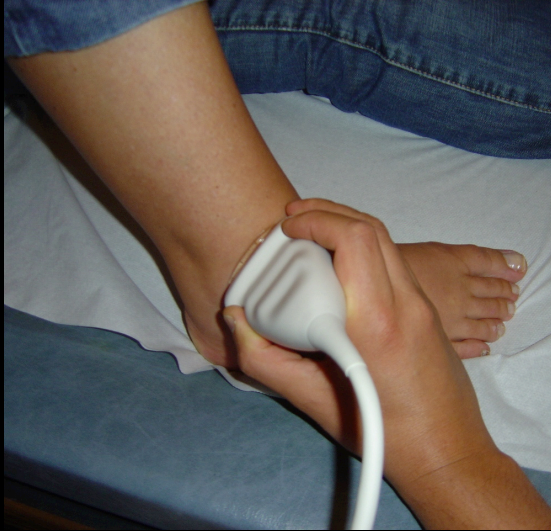

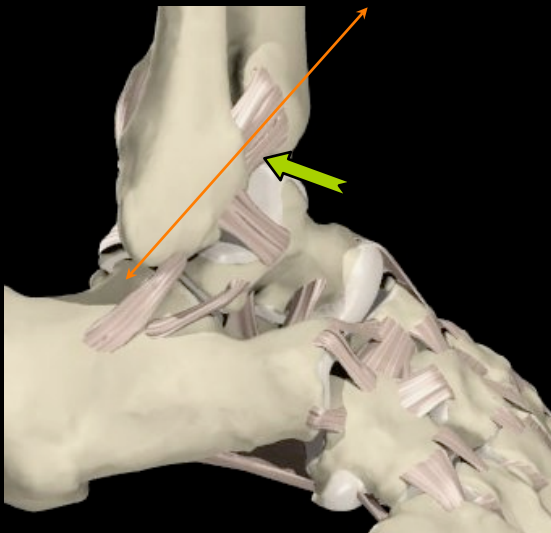

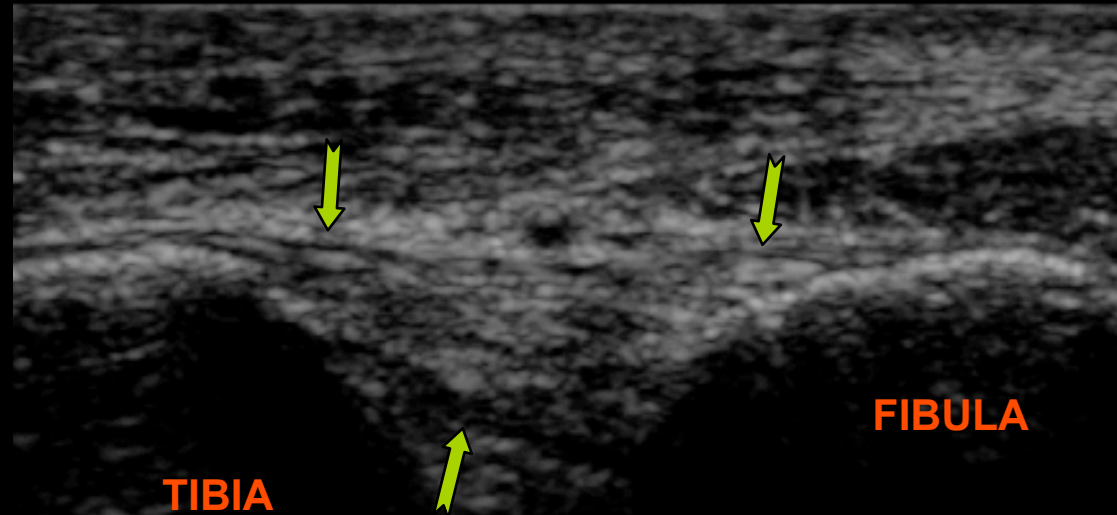

# II - Le Ligament Talo Fibulaire Antérieur (LTFA) Coupe Longitudinale



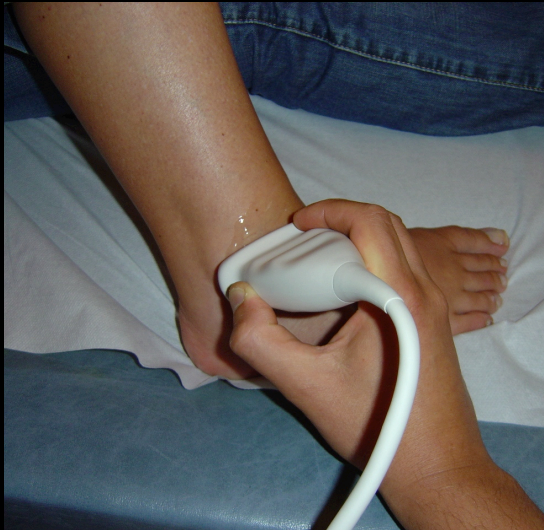

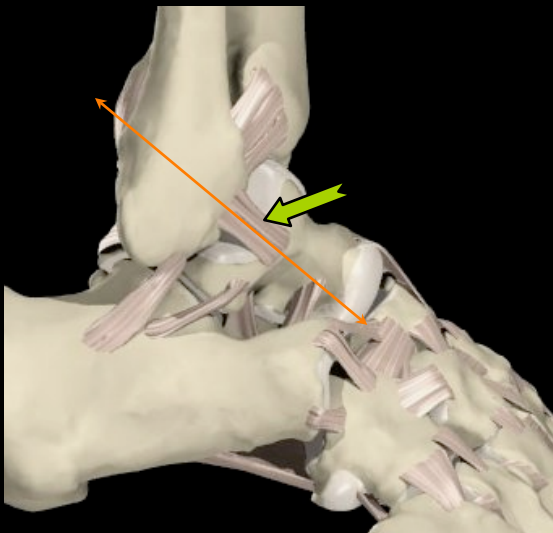

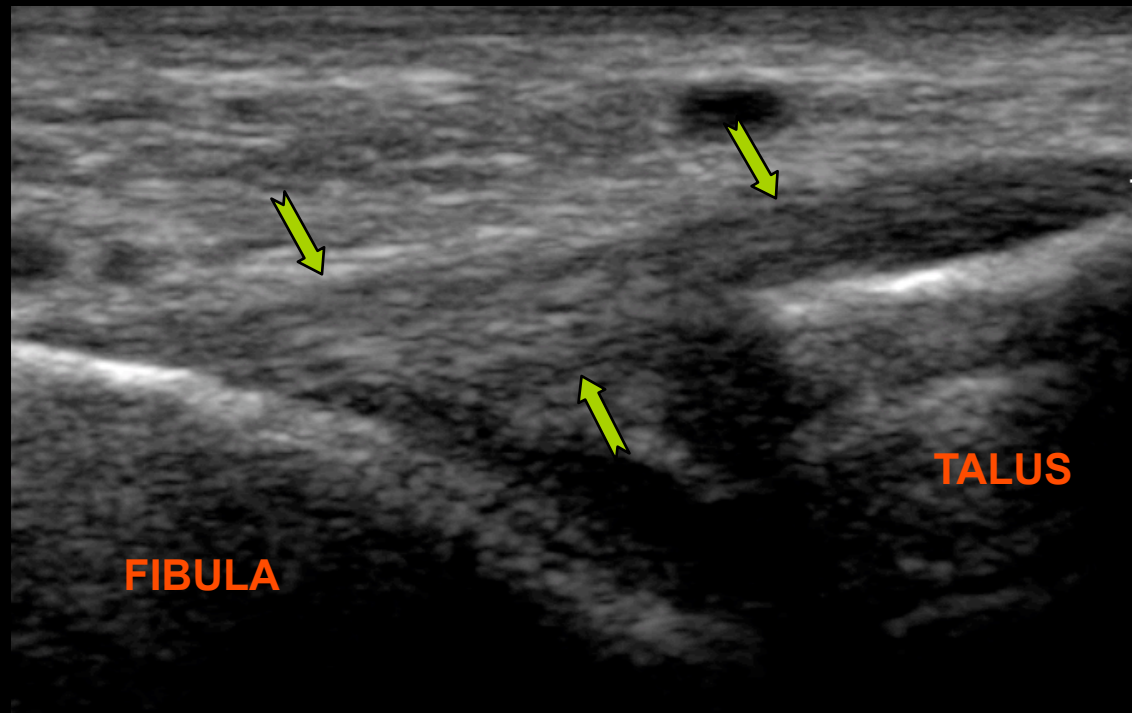

# III - Le Ligament Talo Fibulaire Antérieur (LTFA) Coupe Transversale



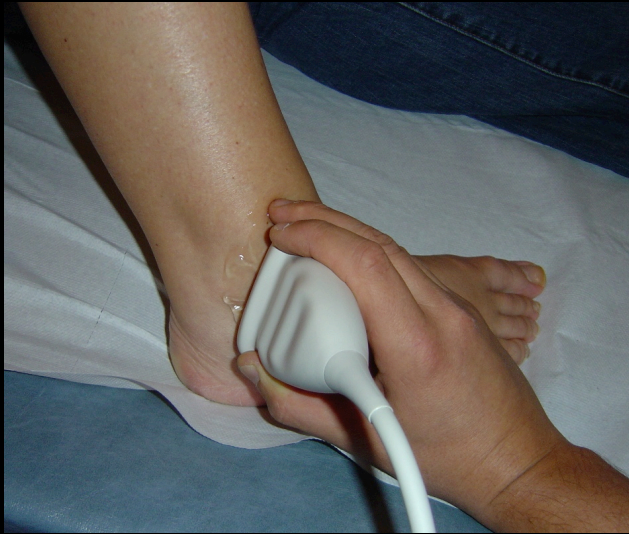

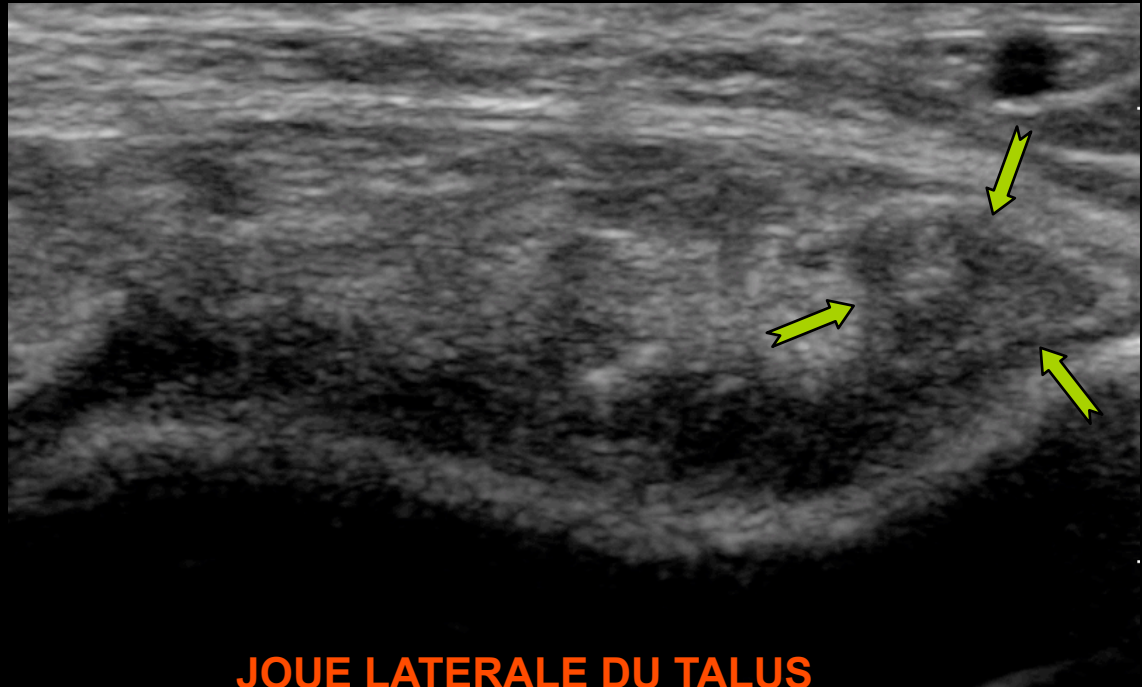

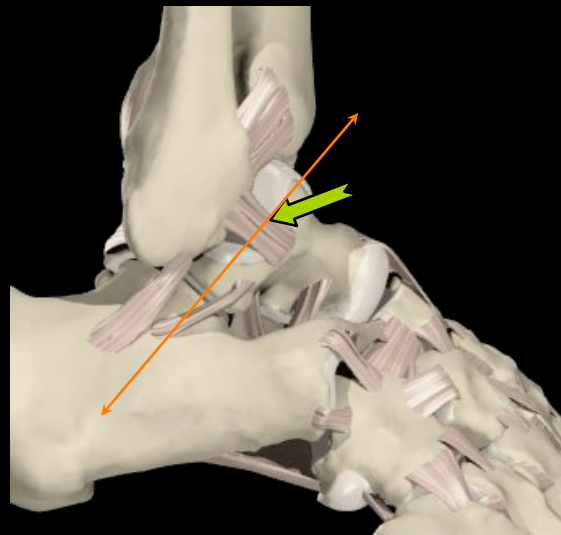

JOUE LATÉRALE DU TALUS

# IV - Le Ligament Fibulo Calcaneéen (LFC)

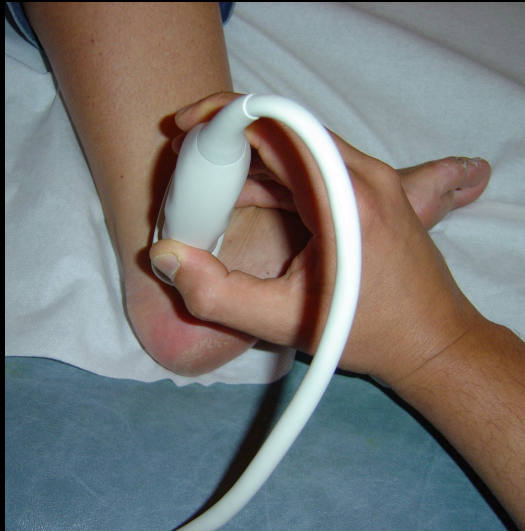

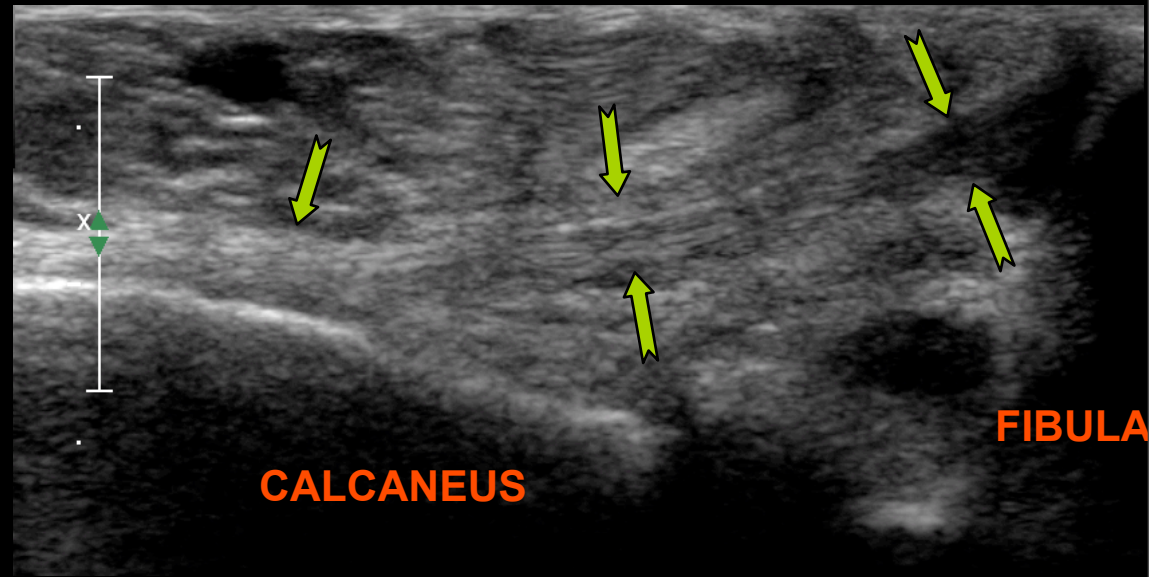

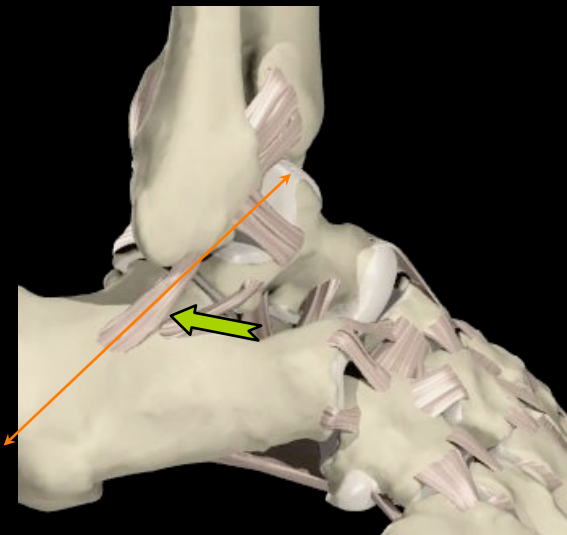

# V - Stabilisation des Fibulaires



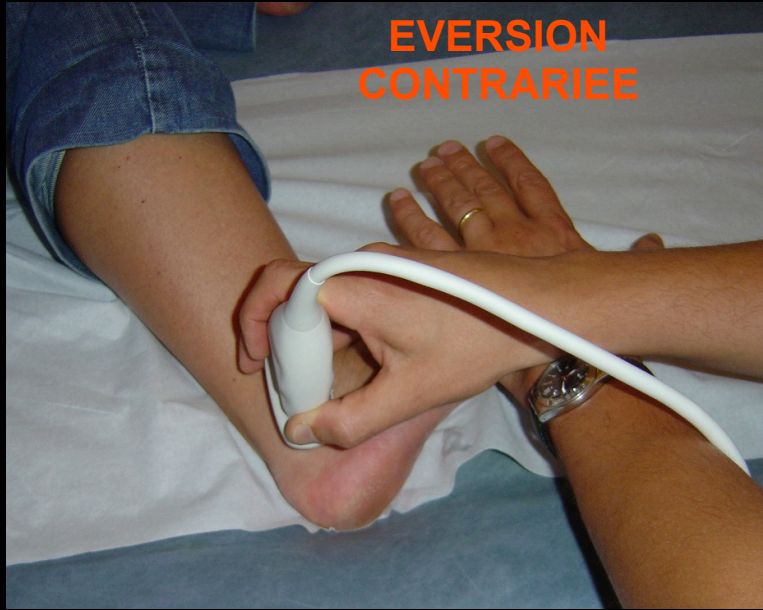

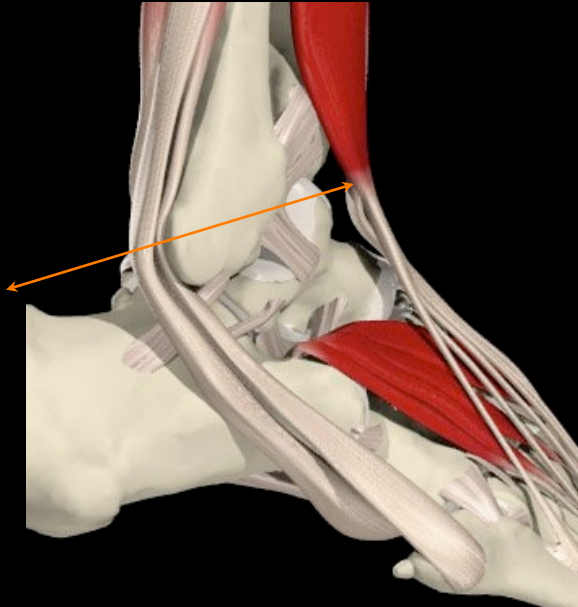

# V - Stabilisation des Fibulaires



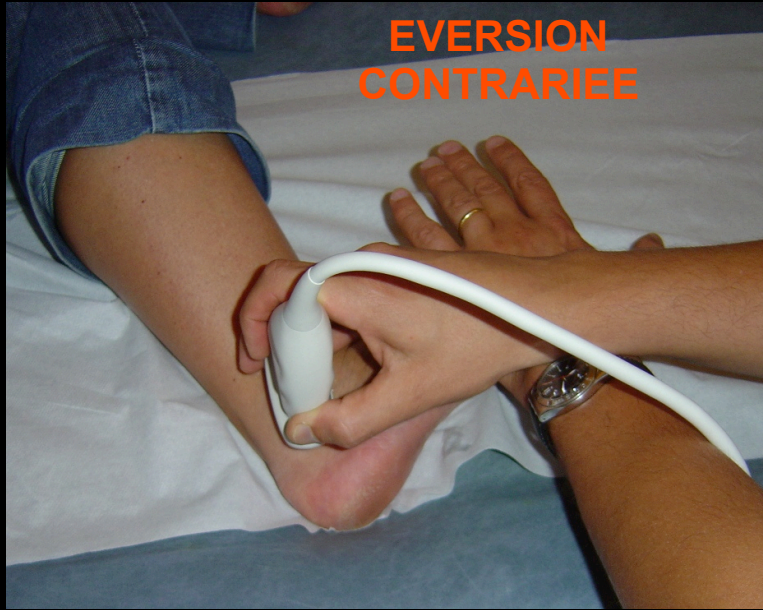

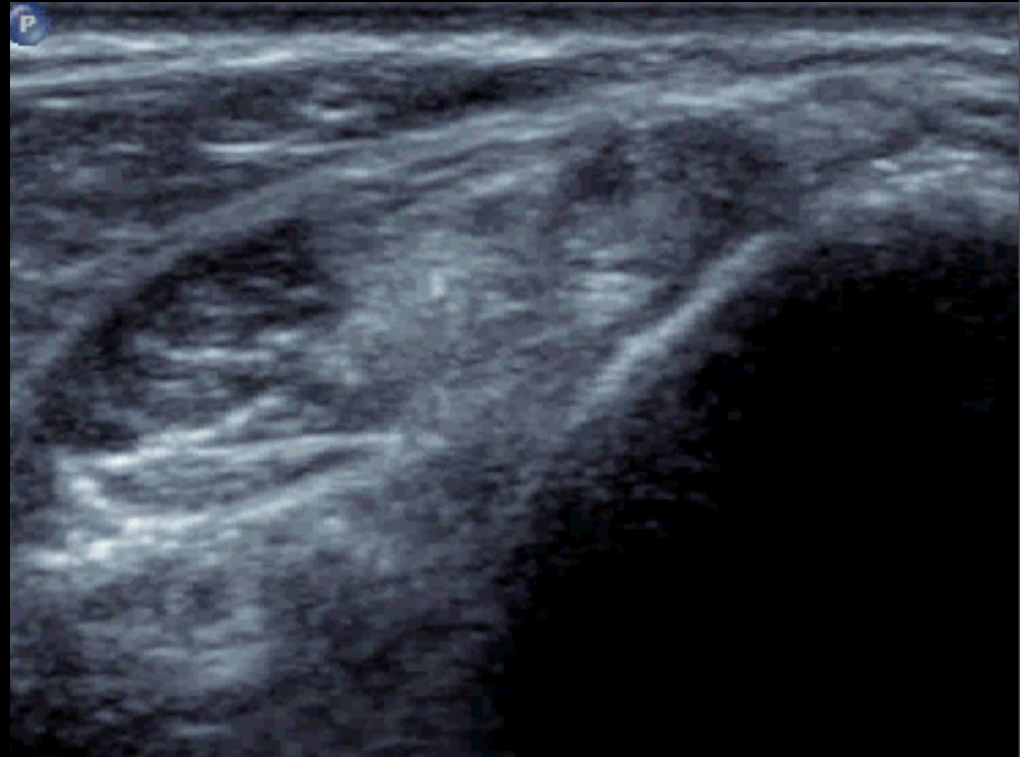

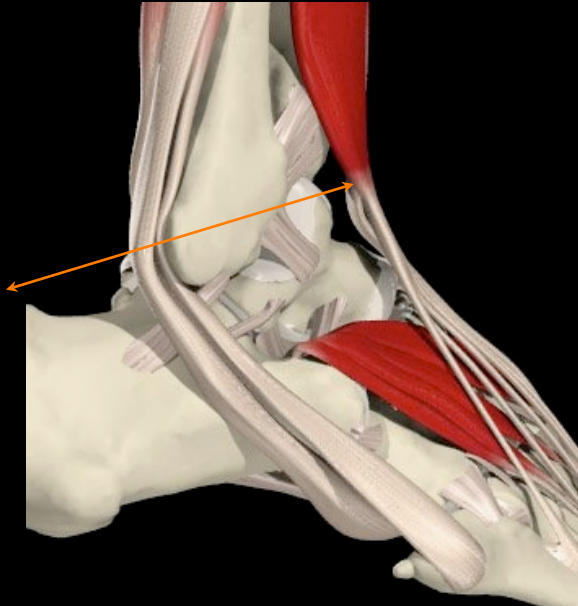

# VI - Le Court Fibulaire



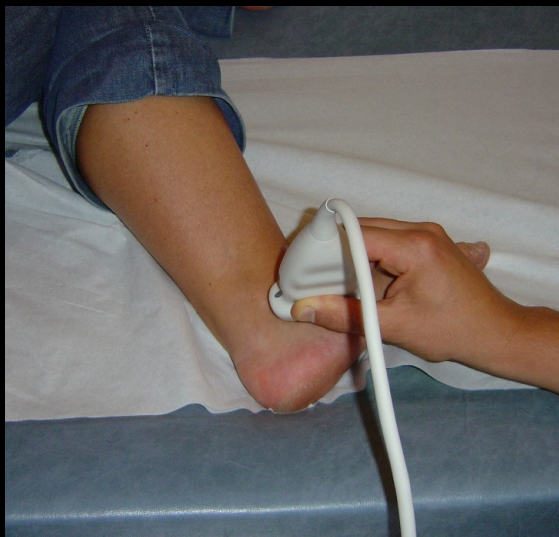

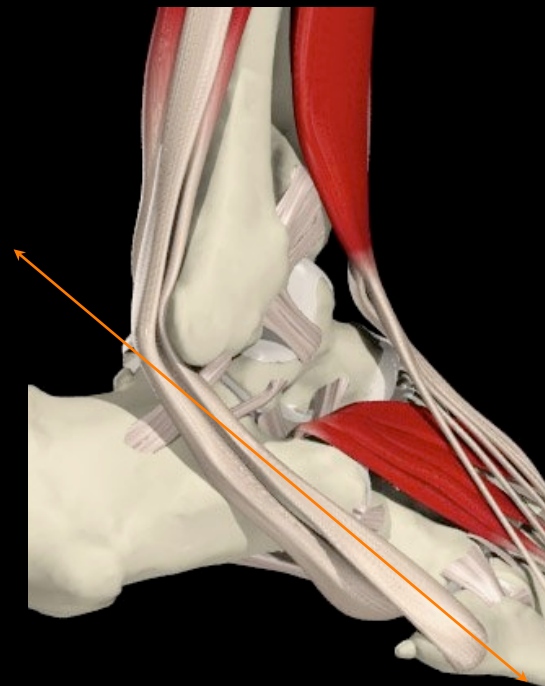

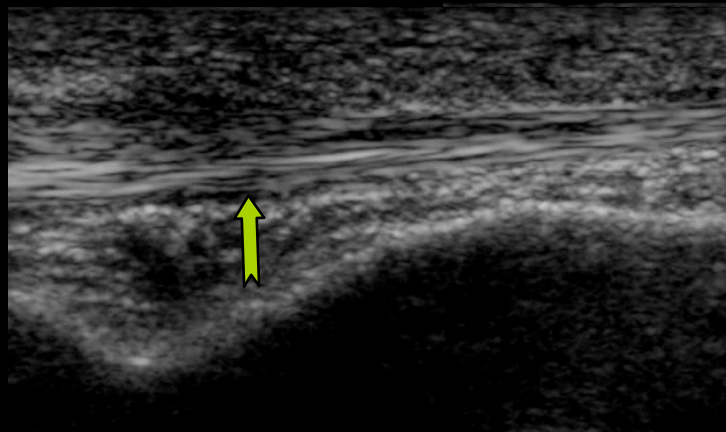

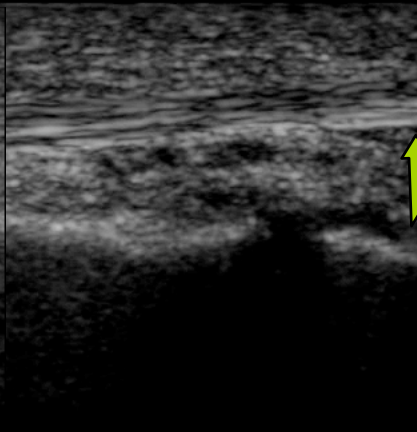

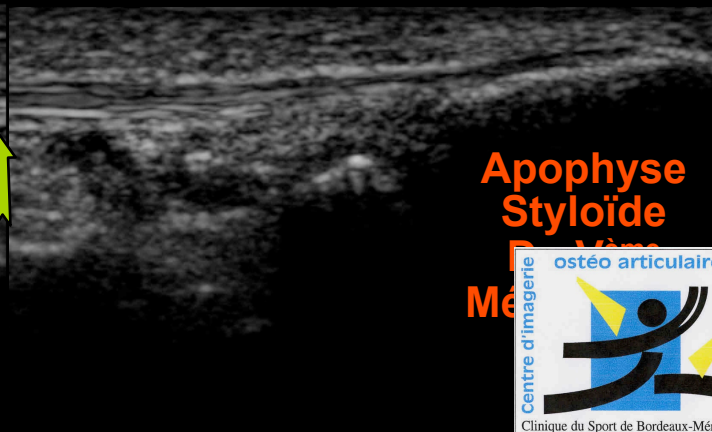

Apophyse  
Styloïde



# VII - Le Long Fibulaire



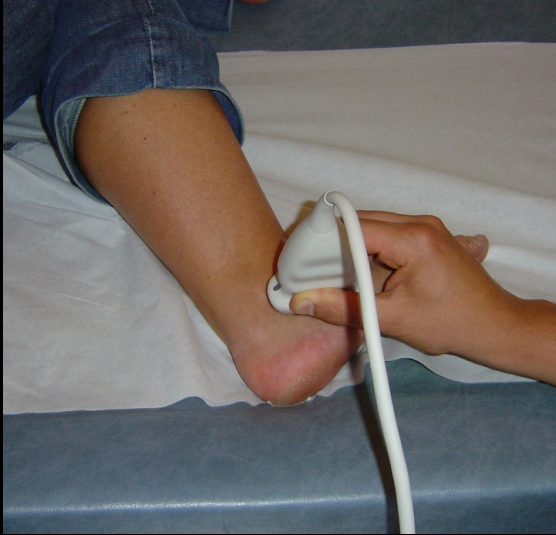

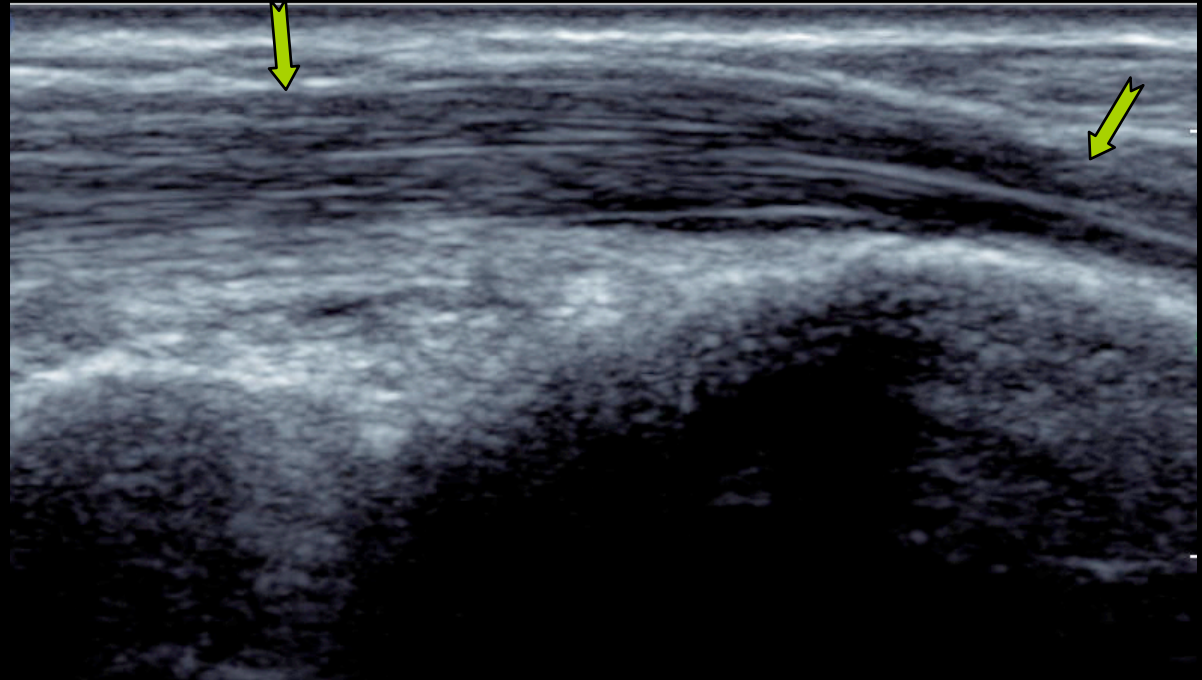

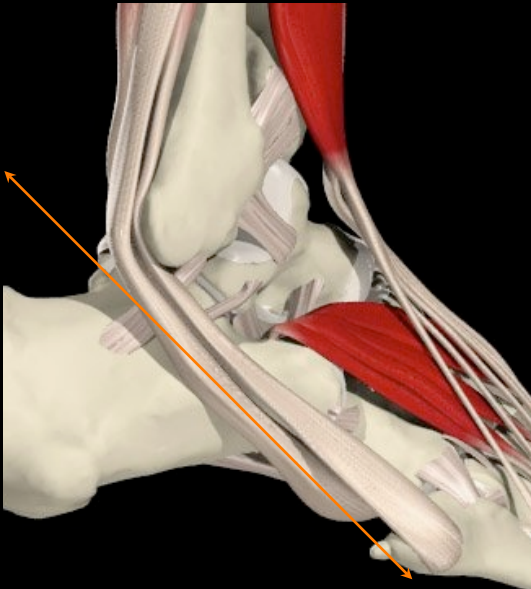

# VIII - L'articulation Talo Crurale

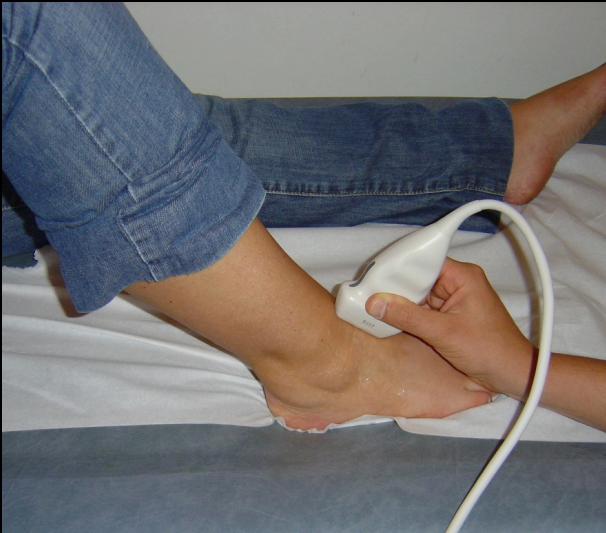

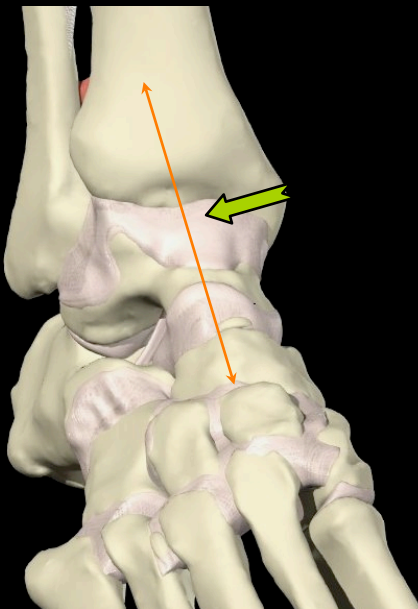

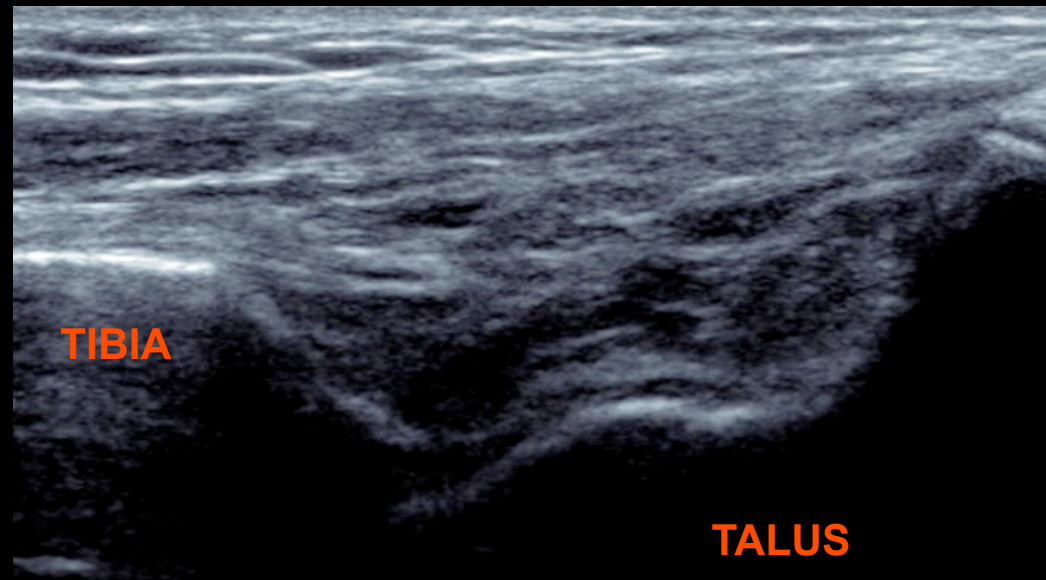

# IX - Le Sinus du Tarse





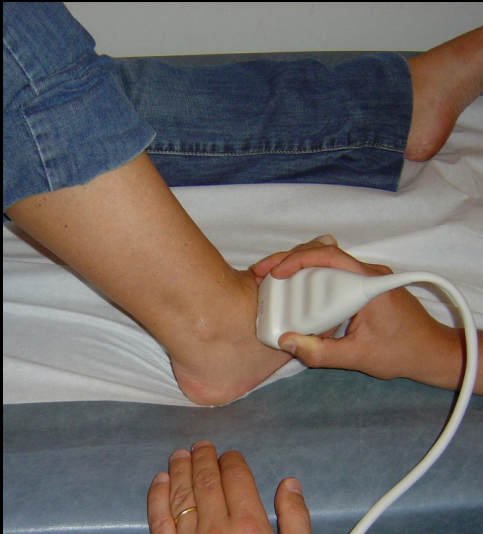

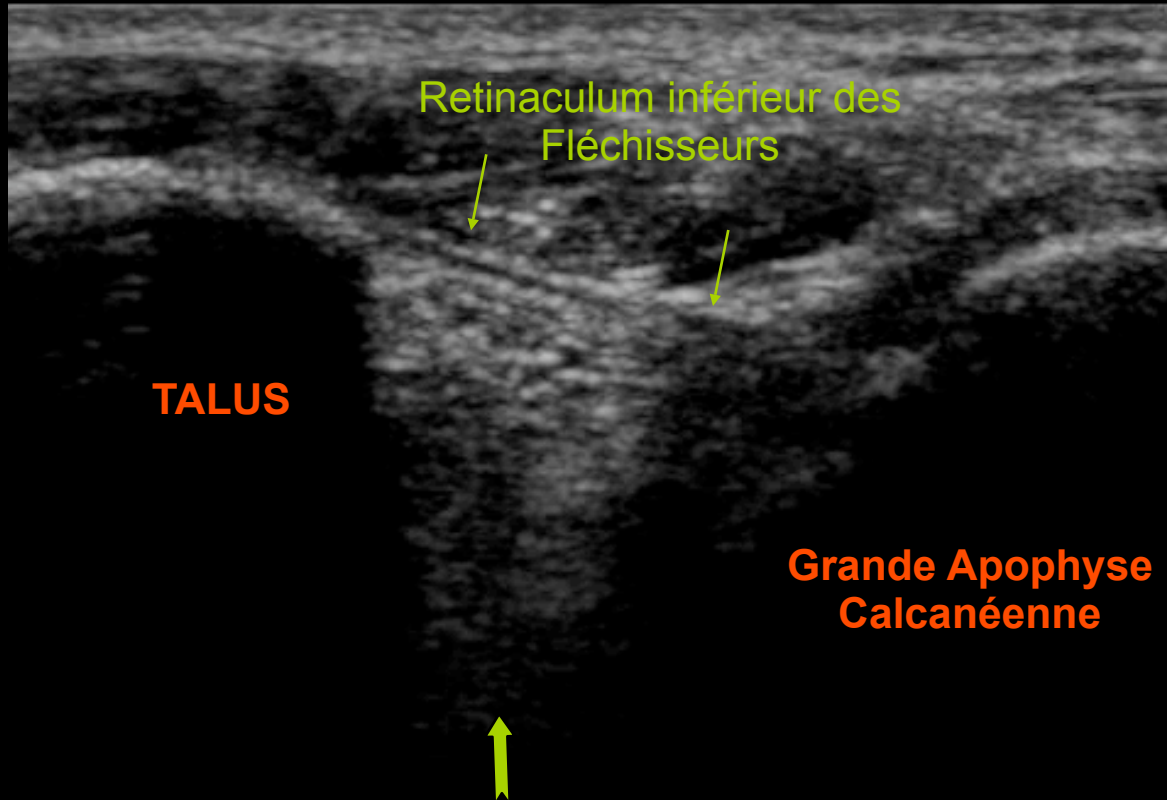

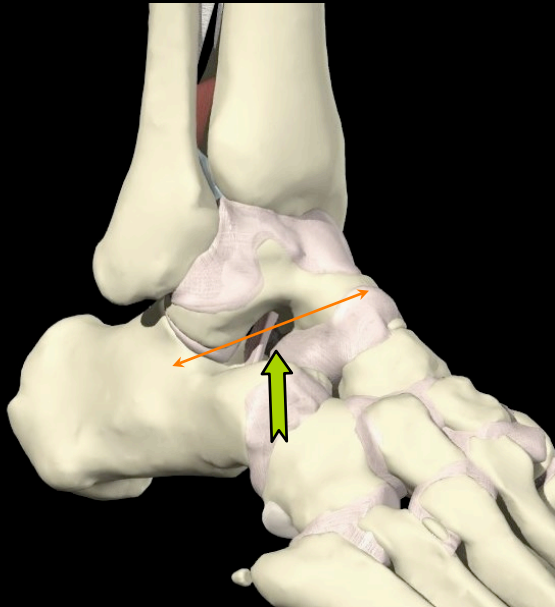

# X - Chopart Latéral : Ligament Calcanéo Cuboïdien



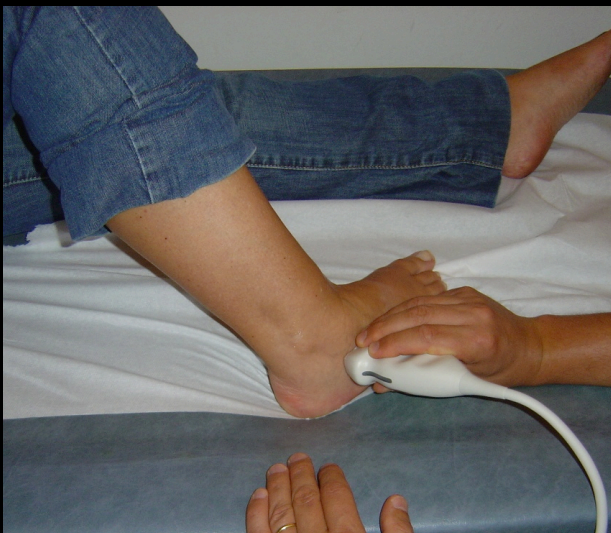

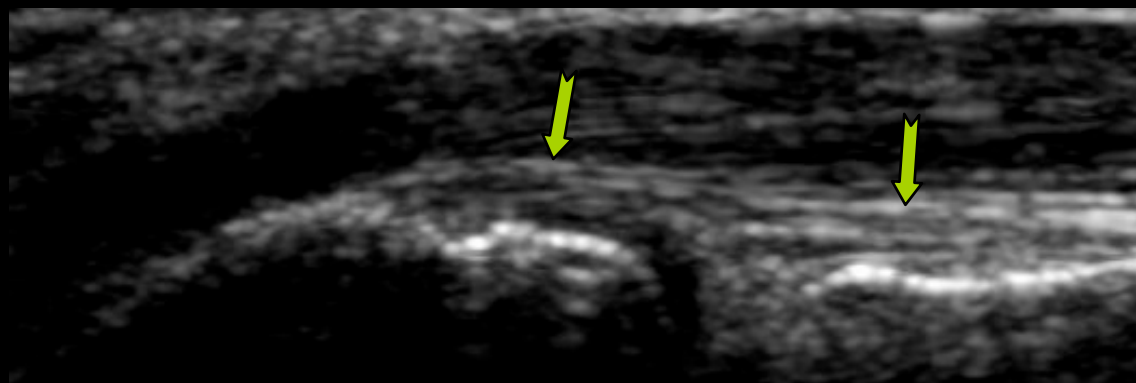

**CALCANEUS**

**CUBOIDE**



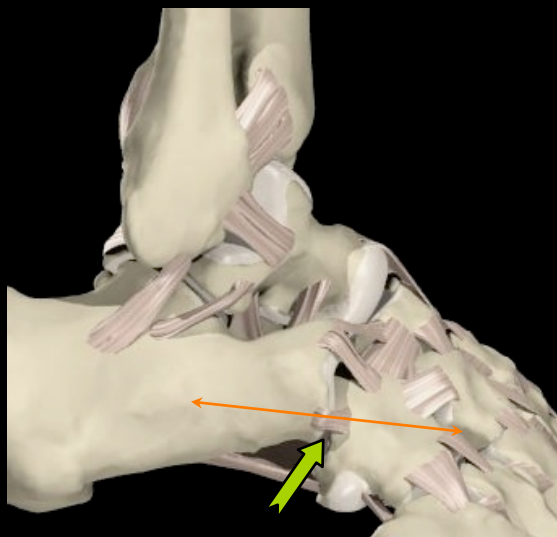

# XI - Chopart Médian : Ligament Bifurqué



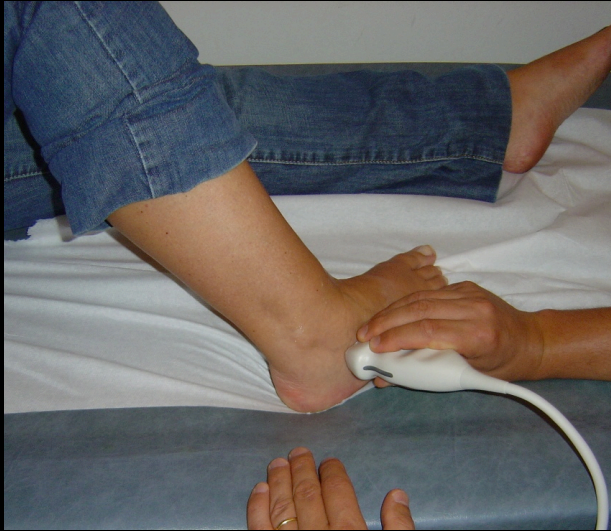

**Processus  
Antéro  
Supérieur du  
Calcaneus  
(PASC)<sup>o</sup>**



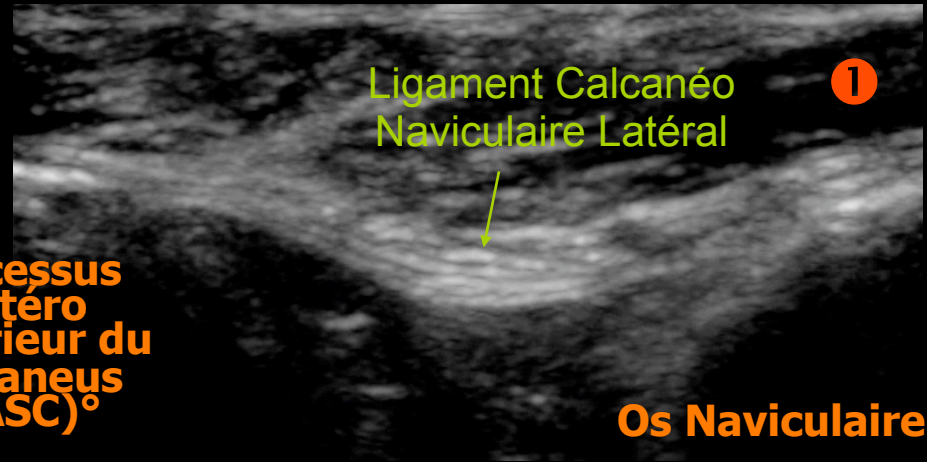

**Ligament Calcanéo  
Naviculaire Latéral**

**1**

**Os Naviculaire**



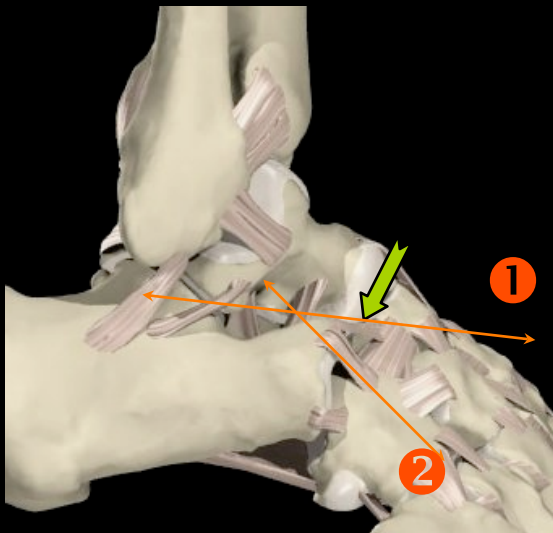

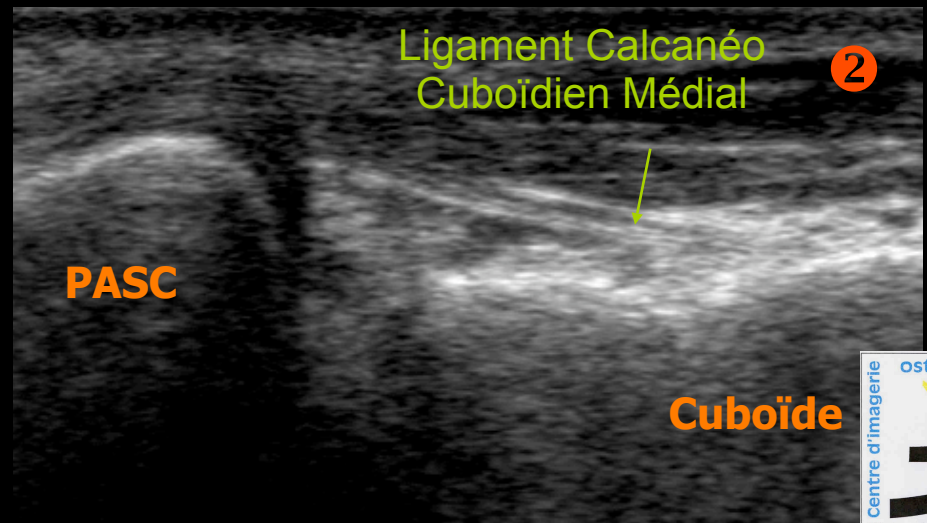

**Ligament Calcanéo  
Cuboïdien Médial**

**2**

**PASC**

**Cuboïde**

# XII - Chopart Supérieur : Ligament Talo Naviculaire

